CASE REPORT

Postpartum Polymyositis Following Intrauterine Fetal Death

Manmohan P Borse¹, Tapas K Sahoo², Kumar V Anand³, Manoj Kumar⁴, Debasish Panda⁵

ABSTRACT

Polymyositis (PM) is an uncommon inflammatory myopathy that affects striated muscles. It causes weakness of the limb girdles, neck, and pharyngeal muscles. We are presenting a case of PM which manifested after intrauterine death (IUD). The patient was referred to our hospital for breathing difficulty, 4 days after delivery of a dead fetus. Initially, she was treated in line of puerperal sepsis and peripartum cardiomyopathy. Patient's cardiopulmonary functions improved but she had persistent high-grade fever. Gross muscle weakness was found on day 5 of admission, involving all four limbs, predominantly in proximal muscles and she had dark colored urine. Laboratory tests revealed myoglobinuria, high serum creatine phosphokinase (CPK) levels, and high lactate dehydrogenase (LDH) levels. Polymyositis diagnosed on the basis of high CPK levels, magnetic resonance imaging (MRI) of cervical spine, electromyography (EMG), and muscle biopsy findings. We question, whether the PM could be pathogenically related to the pregnancy? Literature review of the previously reported cases of PM/dermatomyositis and our case report suggests that pregnancy can trigger the new onset of PM.

Keywords: Creatine phosphokinase, Polymyositis, Postpartum.

Indian Journal of Critical Care Medicine (2020): 10.5005/jp-journals-10071-23541

Introduction

Polymyositis (PM) is an idiopathic inflammatory myopathy that targets predominantly skeletal muscles. It causes symmetrical proximal muscle weakness of limbs in particular while distal muscle weakness tends to be mild. Bulbar muscle involvement can be seen in 30% of patients. The exact etiology of PM is unknown; it is thought to be an immune-mediated syndrome associated with other autoimmune systemic diseases. Evidence supports T-cell (CD8(+)T)-mediated cytotoxic process. Among the myositis-specific autoantibodies, antibodies against aminoacyl transfer ribonucleic acid (t-RNA) synthetases and anti-histidyl-tRNA synthetase (anti-Jo-1) antibodies are associated with PM, but the cause of their production remains unclear. Environmental triggers like infectious viruses [human immunodeficiency virus (HIV), human T-lymphotropic virus-1 (HTLV-1), coxsackievirus B, hepatitis B, and influenza] have been implicated.

Polymyositis and pregnancy association has been reported few times, and most of them reported about the effect of myositis on pregnancy and high-risk pregnancy management in known myositis patients, but the pregnancy itself causing PM is not reported that widely.

CASE DESCRIPTION

A 20-year-old woman, primigravida, transferred to our hospital because of breathing difficulty 4 days after delivering a dead fetus at 24 weeks of gestation. She was intubated in emergency department in view of respiratory distress and shifted to critical care department. There were no significant past medical or genetic history of patient or her family. There was no history of complications like preeclampsia, gestational diabetes, or infections during pregnancy.

On examination, patients' Glasgow coma scale (GCS) was E4M6Vt. Her temperature was 101°F, pulse was 122 beats/minute, and blood pressure was 118/78 mm Hg. No rash was observed. Systemic examination revealed bilateral crepitations. Chest X-ray posteroanterior (PA) view showed bilateral infiltrates and echo assessment showed poor left ventricle (LV) systolic function and

^{1,2,4,5}Critical Care Department, Medanta Hospital, Ranchi, Jharkhand, India

³Department of Neurology, Medanta Hospital, Ranchi, Jharkhand, India

Corresponding Author: Tapas K Sahoo, Critical Care Department, Medanta Hospital, Ranchi, Jharkhand, India, Phone: +91-011-42252404, e-mail: tapask.sahoo@gmail.com

How to cite this article: Borse MP, Sahoo TK, Anand KV, Kumar M, Panda D. Postpartum Polymyositis Following Intrauterine Fetal Death. Indian J Crit Care Med 2020;24(8):731–734.

Source of support: Nil
Conflict of interest: None

no right atrium (RA)/right ventricle (RV) dilatation. Patient was treated in line of pneumonia, sepsis, acute kidney injury (AKI), and peripartum cardiomyopathy. Patient's hemodynamics and cardiopulmonary-renal functions improved but she had persistent high-grade fever. Gross muscle weakness was found on day 5 of admission, involving all four limbs, predominantly in proximal muscles and she had dark colored urine. Laboratory tests revealed positive urine myoglobin, raised erythrocyte sedimentation rate (ESR) 47 mm/hour, raised serum creatine phosphokinase (CPK) levels 109,200 U/L, and raised lactate dehydrogenase (LDH) levels 460 U/L. Thyroid function tests were normal. Systemic lupus erythematosus (SLE) was ruled out based on clinical criteria, negative antinuclear antibody (ANA) and negative anti-dsDNA antibody. Initially, we thought of rhabdomyolysis as a differential diagnosis, as urine myoglobin was positive, CPK was high, but we did not find any major recovery with hemodialysis and other supportive measures. As weakness was more in proximal muscles, we decided to investigate

Inflammatory myopathy was suspected in view of proximal muscle weakness and very high CPK levels. Magnetic resonance imaging (MRI) of cervical spine showed diffuse edema within the neck and shoulder girdle muscles on both sides. Electromyography (EMG) showed myopathic pattern, i.e., polyphasic motor unit

[©] The Author(s). 2020 Open Access This article is distributed under the terms of the Creative Commons Attribution 4.0 International License (https://creativecommons. org/licenses/by-nc/4.0/), which permits unrestricted use, distribution, and non-commercial reproduction in any medium, provided you give appropriate credit to the original author(s) and the source, provide a link to the Creative Commons license, and indicate if changes were made. The Creative Commons Public Domain Dedication waiver (http://creativecommons.org/publicdomain/zero/1.0/) applies to the data made available in this article, unless otherwise stated.

potential of decreased amplitude and duration recorded predominantly in proximal muscles of bilateral upper limbs and lower limbs (Fig. 1). Muscle biopsy from the left thigh muscle showed an inflammatory reaction as evident by endomysial infiltration with lymphocytes along with few necrotic muscle fibers (Fig. 2). Polymyositis diagnosed based on Bohan's criteria³ and she was started on high dose of intravenous (IV) steroids for first 3 days (methylprednisolone—1 g/day) then prednisolone 60 mg/day. Tracheostomy was performed on day 10 in view of prolonged ventilation. She responded well to the steroids and other supportive measures, her limbs power recovered progressively, and CPK levels decreased from more than 1 lac to less than 20 thousands by the end of second week).

She was liberated from mechanical ventilator and decannulated on day 19 of admission, but her bulbar weakness persisted resulting in intermittent cough, intolerance to oral feeds, and retained secretions. Videolaryngoscopy was performed which confirmed dysphagia due to cricopharyngeal muscle discordance, because of that we continued to feed her through Ryles tube. She improved gradually; her CPK levels decreased to 1066 U/L. She was able to walk without support, started to take oral feeds, and was discharged on tapering dose of oral steroids. Patient was followed up after 2 weeks then monthly. Prednisone dose at 60 mg/day given for 6 weeks, then the steroid dose was tapered every week by 5 mg for 8 weeks and then tapered off by 2.5 mg every week. She was counseled to avoid to get conceive for a year at least.

DISCUSSION

Pregnancy has been involved in eruption of various autoimmune diseases like SLE⁴ and associated with bad consequences in diffuse scleroderma patients. Diseases like myasthenia gravis and multiple sclerosis⁷ have been diagnosed or relapsed in postpartum period. Autoimmune disease may be erupted because of the change in immune function or as a repercussion of passing of fetal cells into the maternal circulation during pregnancy.8 Bianchi et al. suggested that fetal cells can remain in maternal circulation following delivery.9 Fetal microchimerism can increase the vulnerability to systemic scleroderma in postpartum. 10 Katz reported aggravation of herpes gestationis in postpartum due to drop in progesterone levels; these maternal hormonal changes can trigger autoimmune disease.¹¹ These changes in immune system and maternal hormones may justify the onset of PM in postpartum. Pinheiro et al. suggested that reduction in the humoral response to certain viral antigens explains the association between pregnancy and dermatomyositis (DM).¹² Gutierrez et al. studied 18 women with PM/DM to find the potential effect of pregnancy on the disease and the effect of disease on pregnancy. They observed three patients with prior quiescent disease, which aggravated during pregnancy, their observations allowed them to think that pregnancy as a trigger factor for the onset and exacerbation of PM/DM.¹³

Silva et al. reported 15 patients (9 DM and 6 PM) who developed the disease in antepartum and 7 patients (4 DM and 3 PM) who

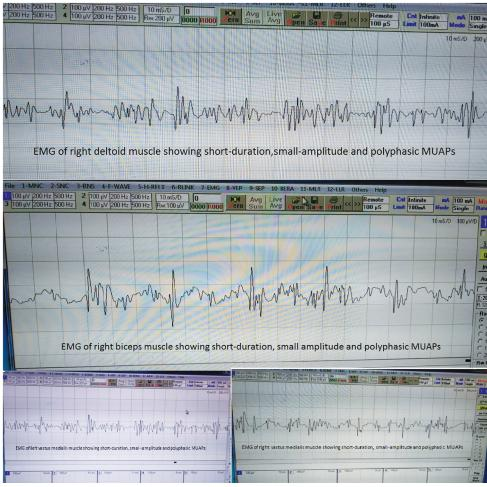

Fig. 1: EMG shows myopathic pattern i.e., polyphasic motor unit potential of decreased amplitude and duration



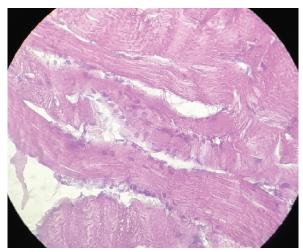

Fig. 2: Muscle fibers showing increased internal nuclei with endomysial lymphocytes along with degeneration of fibers

developed the disease in postpartum. They concluded that severity of maternal disease speculate the fetal prognosis. Severe the myopathy, greater the chance of fetal loss. ^{14,15} Missumi et al. reported four cases of myositis (two DM and two PM) developed in postpartum. All patients responded well to steroid and other immunosuppressant drugs. ¹⁶

Other case reports which have reported myositis after child birth or abortion, suggesting that the fetal antigens or maternal hormonal changes precipitate disease activity during pregnancy.^{17–22}

Takei et al. reported a similar case of postpartum PM following intrauterine fetal death. They suggested PM should be considered as differential diagnosis of puerperal fever.¹⁷ Noelyn et al. reported the case of PM in a pregnancy complicated by stillbirth and placental massive perivillous fibrinoid deposition (MPFD). They suggested the possibility of role of the placenta in autoimmune disease.¹⁸ Papapetropoulos et al. reported a case of PM with three pregnancies.

They concluded that the incidence of PM during one pregnancy does not guarantee its recurrence in next pregnancy. They suggested that women should be counseled to avoid to get conceive during the active disease and regular follow-up is essential even if pregnancy occurs in remission.¹⁹

Kanoh et al. reported a case of DM following delivery of a healthy baby. They suggested that pregnancy can elicit the onset of DM.

They classified pregnancy-related DM into two types; type I—disease aggravated in pregnancy and tends to improve following delivery, type II—has postpartum onset.²⁰ Lee and Yoo reported a case of postpartum DM and discussed earlier reported cases. They concluded that pregnancy can elicit the onset of DM.²¹ Yassaee et al. reported a case of amyopathic dermatomyositis (ADM) following a spontaneous abortion and progressed 2 years later to classic DM following the delivery of a healthy baby.²²

We are reporting a case of PM which manifested following the delivery of dead fetus. The disease process could have started peripartum but it manifested first in postpartum. Postpartum PM is rare, with only few reported cases. Though our patient's initial presentation was more suggestive of pneumonia, sepsis, and peripartum cardiomyopathy, but after few days she developed myoglobinuria and had gross symmetrical proximal predominant muscle weakness. On further evaluation, definitive diagnosis of PM was established. She had excellent response to corticosteroids, as her limb muscle weakness improved in 2nd week but dysphagia which was reported in 30% of patients persisted till 7th week.

Conclusion

This case of PM which manifested following delivery indicates the possibility of new onset PM during postpartum period and it should be considered as differential diagnosis of puerperal fever. Literature review of the previously reported cases of PM/DM and our case report suggests that pregnancy can trigger the new onset of PM.

CONSENT

Written informed consent was acquired from the patient prior to writing this case report.

REFERENCES

- O'Hanlon TP, Miller FW. Genetic risk and protective factor for the idiopathic inflammatory myopathies. Curr Rheumatol Rep 2009;11(4):287–294. DOI: 10.1007/s11926-009-0040-2.
- Dobloug C, Garen T, Bitter H, Stjärne J, Stenseth G, Grøvle L, et al. prevalence and clinical characteristics of adult polymyositis and dermatomyositis; Data from a large and unselected Norwegian cohort. Ann Rheum Dis 2015;74(8):1551–1556. DOI: 10.1136/ annrheumdis-2013-205127.
- Bohan A. History and classification of polymyositis and dermatomyositis. Clin Dermatol 1988;6(2):3–8. DOI: 10.1016/0738-081X(88)90044-2.
- Khamashta MA, Ruiz-Irastorza G, Hughes GRV. Systemic lupus erythematosus flares during pregnancy. Rheum Dis Clin North Am 1997;23(1):15–30. DOI: 10.1016/S0889-857X(05)70312-4.
- Steen VD. Scleroderma and pregnancy. Rheum Dis Clin North Am 1997;23(1):133–147. DOI: 10.1016/S0889-857X(05)70319-7.
- Fraser D, Turner JWA. Myasthenia gravis and pregnancy. Proc R Soc Med 1963;56(5):379–381. DOI: 10.1177/003591576305600523.
- Korn-Lubetzki I, Kahana E, Cooper G, Abramsky O. Activity of multiple sclerosis during pregnancy and puerperium. Ann Neurol 1984;16(2):229–231. DOI: 10.1002/ana.410160211.
- Nelson JL. Pregnancy, immunology and autoimmune disease. J Reprod Med 1998;43(4):335–340.
- Bianchi DW, Zickwolf GK, Weil GJ, Sylvester S, DeMaria MA. Male fetal progenitor cells persist in maternal blood for as long as 27 years postpartum. Proc Natl Acad Sci USA 1996;93(2):705–708. DOI: 10.1073/pnas.93.2.705.
- Nelson JL, Furst DE, Maloney S, Gooley T, Evans PC, Smith A, et al. Microchimerism and HLAcompatible relationships of pregnancy in scleroderma. Lancet 1998;351(9102):559–562. DOI: 10.1016/S0140-6736(97)08357-8.
- Katz SI. Herpes gestationis. In: Fitzpatrick TB, Eisen AZ, Wolff K, et al., ed. Dermatology in General Medicine. 4th edn., New York: McGraw-Hill; 1993. pp. 626–629.
- Pinheiro GdaR, Goldenberg J, Atra E, Pereira RB, Camano L, Schmidt B. Juvenile dermatomyositis and pregnancy: report and literature review. J Rheumatol 1992;19(11):1798–1801.
- Gutierrez G, Dagnino R, Mintz G. Polymyositis/dermatomyositis and pregnancy. Arthritis Rheum 1984;27(3):291–294. DOI: 10.1002/ art.1780270307.

- Silva CA, Sultan SM, Isenberg DA. Pregnancy outcome in adultonset idiopathic inflammatory myopathy. Rheumatology (Oxford) 2003;42(10):1168–1172. DOI: 10.1093/rheumatology/keg318.
- Steiner I, Averbuch-Heller L, Abramsky O, Raz E. Postpartum idiopathic polymyositis. Lancet 1992;339(8787):256. DOI: 10.1016/0140-6736(92)90073-C.
- Missumi LS, Souza FH, Andrade JQ, Shinjo SK. Pregnancy outcomes in dermatomyositis and polymyositis patients. Rev Bras Reumatol 2015;55(2):95–102. DOI: 10.1016/j.rbr.2014.10.001.
- 17. Takei R, Suzuki S, Kijima K, Sawa R, Yoneyama Y, Asakura H, et al. First presentation of polymyositis postpartum following intrauterine fetal death. Arch Gynecol Obstet 2000;264(1):47–48. DOI: 10.1007/PL00007487.
- 18. Noelyn AH, Christopher J, Martha N, Highton J. Pregnancy related polymyositis and massive perivillous fibrin deposition in the placenta:

- are they pathogenetically related? Arthritis Rheum 2006;55(1):154–156. DOI: 10.1002/art.21710.
- Papapetropoulos T, Kanellakopoulou N, Tsibri E, Paschalis C. Polymyositis and pregnancy: report of a case with three pregnancies. J Neurol Neurosurg Psychiatry 1998;64(3):406. DOI: 10.1136/jnnp.64.3.406.
- 20. Kanoh H, Izumi T, Seishima M, Nojiri M, Ichiki Y, Kitajima Y. A case of dermatomyositis that developed after delivery: the involvement of pregnancy in the induction of dermatomyositis. Br J Dermatol 1999;141(5):897–900. DOI: 10.1046/j.1365-2133.1999.03165.x.
- 21. Lee SI, Yoo WH. Postpartum-onset dermatomyositis: case report and literature review. Mod Rheumatol 2002;12(4):362–365. DOI: 10.3109/s101650200066.
- 22. Yassaee M, Kovarik CL, Werth VP. Pregnancy-associated dermatomyositis. Arch Dermatol 2009;145(8):952–953.

