

Invasive pulmonary aspergillosis in an immunocompetent patient with severe dengue fever

Prashant Nasa, Rohit Yadav¹, S.K. Nagrani², Sanjay Raina², Ankur Gupta³, Shakti Jain⁴

We report a case of a 65-year-old female diagnosed with sever dengue fever. She started showing recovery from dengue fever with medical management. On day 6 of admission, she had leukocytosis, altered mental sensorium, and hemoptysis. Chest tomography showed air space consolidation with multiple nodules in the left upper and middle lobe sputum and bronchoalveolar lavage cultures were positive for *Aspergillus flavus*. The patient showed improvement with voriconazole and therapy was continued for 6 weeks.

Keywords: Dengue fever, fungal pneumonia, invasive pulmonary aspergillosis



Introduction

Invasive pulmonary aspergillosis (IPA) is a serious disease and has been found mainly in immune-compromised patients. We report a case of a 65-year-old female patient who was admitted with severe dengue fever and developed IPA during recovery from dengue fever.

Case Report

The case we present here is about a 65-year-old female patient who was admitted in intensive care unit (ICU) with a history of fever since 5 days, pain abdomen and decreased urine output. She had no previous history of any comorbidity.

On admission, her blood pressure was 110/70 mmHg, heartrate98beats/min, and respiratory rate28breaths/min. Physical examination revealed dry skin and oral mucosa, and tender right hypochondrium. On laboratory analysis, her serum glucose was 124 mg/dL, creatinine

From:

Correspondence:

1.3 mg/dL, hematocrit 39%, platelets 50,000/mm³, and leukocytes 11,000/mm³ (70% neutrophils), serum amylase 677 U/L and serum lipase 580 U/L, and dengue serology (IgM and IgG) was positive. The electrocardiogram showed sinus tachycardia, chest radiography was normal.

The provisional diagnosis of severe dengue fever with acute pancreatitis and acute kidney injury (AKI) was made and she was resuscitated as per World Health Organization guidelines.^[1] She was not started on any antibiotics in the absence of any associated bacterial infection and her chest X-ray was within normal limits. On day 2, her renal functions deteriorated with decrease urine output, arterial blood gas showed metabolic acidosis and hyperkalemia, for which she was hemodialyzed. In view of persistent anuria, she required alternate day hemodialysis. On day 6, she developed cough with mucoid expectoration, tachypnea and hemoptysis. Her chest X-ray showed new left lingular lobe and upper lobe nonhomogenous infiltrates [Figure 1]. Tomography of the chest showed air space consolidation with multiple nodules in the left upper and middle lobe [Figure 2]. Sputum examination revealed branched septate hyphae on gram's stain and sputum cultures grew Aspergillus flavus (A. flavus). Fiber-optic bronchoscopy and bronchoalveolar lavage (BAL) done on day 8, also was

Consultant and Coordinator, Department of Critical Care Medicine, ¹Attending Consultant, Department of Critical Care Medicine, ²Senior Consultant, Department of Internal Medicine, ³Consultant, Department of Nephrology, ⁴Attending Consultant, Department of Microbiology, Max Superspeciality Hospital, Shalimar Bagh, New Delhi, India

Dr. Prashant Nasa, Max Superspeciality Hospital, Shalimar Bagh, New Delhi, India. E-mail: dr.prashantnasa@hotmail.com

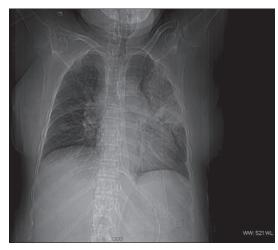

Figure 1: Chest X-ray showing left lingular lobe and upper lobe nonhomogenous infiltrates

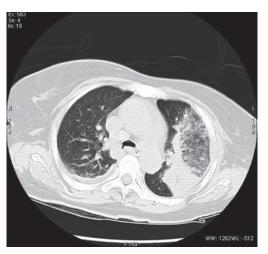

Figure 2: Tomography of the chest showing air space consolidation with multiple nodules in the left upper and middle lobe

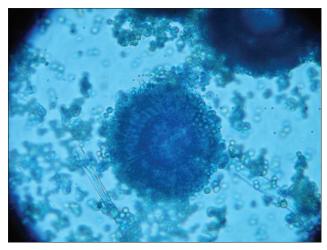

Figure 3: Lactophenol cotton blue tease mount showing conidiophores of Aspergillus flavus $(\times 40)$

positive for *A. flavus* [Figure 3]. She was started on intravenous voriconazole 800 mg/1st day, 400 mg/day

for 2 days more and then switched to oral voriconazole 400 mg/day in two divided doses with suspicion of IPA. She started showing clinical improvement with resolution of AKI and was discharged from ICU on day 9 and from hospital on day 11. She was continued on oral voriconazole for 6 weeks and her chest X-ray showed clearance of consolidation.

Discussion

Invasive pulmonary aspergillosis is a serious disease and has been found mainly in immunocompromised patients.^[2] In an immunocompetent host IPA is infrequent and has been found in especially two risk-groups: patients with severe chronic obstructive pulmonary disease (COPD) and critically ill patients.^[2]

Invasive pulmonary aspergillosis in critically ill patients without the classical risk factors described for IPA such as neutropenia, leukemia, hematopoietic stem cell transplantation, corticosteroids and broad spectrum antibiotics has been reported and the mortality is high.^[3,4] Meersseman *et al.*, in a retrospective study, found an incidence of 5.8% of invasive aspergillosis in a medical ICU and pulmonary involvement was present in most these cases. About 70% of the cases were patients without leukemia or cancer and the disease had a high mortality rate exceeding 90%.^[3] In another study of critically ill patients, 172 had positive sputum samples for Aspergillus, of which 83 had IPA, and 60% of the patients had no known risk factors for IPA.^[4] The risk factors described for IPA such as COPD, systemic corticosteroid therapy, nonhematological malignancy, chronic renal or liver disease, diabetes mellitus, HIV infection, autoimmune diseases, extensive burns, and malnutrition are commonly present in critically ill patients. Another proposed mechanism is disturbance in immunoregulation in critically ill patients which predisposes them invasive aspergillosis.^[2,4]

In our case, patient had no above-mentioned risk factors; however the patent had severe dengue fever. IPA has been reported in isolated case reports of patients with immunosupression with viral infections like influenza virus.^[5,6] This is first case to our knowledge where IPA is found in a patient with severe dengue fever. The viral induced cell mediated immunity suppression has been proposed as the increased risk of IPA in these patients.^[6]

The gold standard for diagnosis of IPA requires a histological demonstration of tissue obtained by thoracoscopic or open-lung biopsy invasion by the fungus and the growth of *Aspergillus* species on culture.^[7] However, in view of high mortality with IPA in critically ill patients, clinical diagnostic criteria can be used and early antifungal therapy should be started once IPA is suspected in these patients.^[2,8] Bronchoscopy with BAL is generally helpful in the diagnosis of IPA, especially in patients with clinical and radiolographically lung involvement.^[2] The tissue confirmation in our case could not be done in view of coexistent thrombocytopenia with high bleeding risk for invasive open or trans-bronchial biopsy.

In our patient with respiratory distress and hemoptysis with new onset parenchymal infiltrates along with two consecutive samples from respiratory secretions including BAL and positive for *A. flavus* and therapeutic response to voriconazole confirmation requires tissue diagnosis or BAL fluid galactomannan levels. The evidence in the present case points to probable IPA. In the absence of classical risk factors of IPA, we propose the risk factor for IPA in this case is infection with dengue virus. However, such causal relationship warrants further research.

Conclusion

Invasive pulmonary aspergillosis is rare in patients with severe dengue fever. However, in view of high mortality with IPA, especially in critically ill patients, a high index of suspicion is required to ensure timely diagnosis and treatment of this potentially lethal condition.

References

- Comprehensive Guidelines for Prevention and Control of Dengue Fever and Dengue Haemorrhagic Fever. World Health Organization, 2011. Available from: http://www.who.int/csr/disease/dengue/en/. Last Accessed on 2013 05.
- Kousha M, Tadi R, Soubani AO. Pulmonary aspergillosis: A clinical review. Eur Respir Rev 2011;20:156-74.
- Meersseman W, Vandecasteele SJ, Wilmer A, Verbeken E, Peetermans WE, Van Wijngaerden E. Invasive aspergillosis in critically ill patients without malignancy. Am J Respir Crit Care Med 2004;170:621-5.
- Vandewoude KH, Blot SI, Depuydt P, Benoit D, Temmerman W, Colardyn F, et al. Clinical relevance of Aspergillus isolation from respiratory tract samples in critically ill patients. Crit Care 2006;10:R31.
- Vehreschild JJ, Bröckelmann PJ, Bangard C, Verheyen J, Vehreschild MJ, Michels G, et al. Pandemic 2009 influenza A (H1N1) virus infection coinciding with invasive pulmonary aspergillosis in neutropenic patients. Epidemiol Infect 2012;140:1848-52.
- Ohnishi T, Andou K, Kusumoto S, Sugiyama H, Hosaka T, Ishida H, et al. Two cases of successfully treated invasive pulmonary aspergillosis following influenza virus infection. Nihon Kokyuki Gakkai Zasshi 2007;45:349-55.
- Ruhnke M, Böhme A, Buchheidt D, Donhuijsen K, Einsele H, Enzensberger R, et al. Diagnosis of invasive fungal infections in hematology and oncology - Guidelines of the Infectious Diseases Working Party (AGIHO) of the German Society of Hematology and Oncology (DGHO). Ann Hematol 2003;82 Suppl 2:S141-8.
- Garnacho-Montero J, Amaya-Villar R. A validated elinical approach for the management of aspergillosis in critically ill patients: Ready, steady, go! Crit Care 2006;10:132.

How to cite this article: Nasa P, Yadav R, Nagrani SK, Raina S, Gupta A, Jain S. Invasive pulmonary aspergillosis in an immunocompetent patient with severe dengue fever. Indian J Crit Care Med 2014;18:323-5.

Source of Support: Nil, Conflict of Interest: None declared.

Staying in touch with the journal

- Table of Contents (TOC) email alert Receive an email alert containing the TOC when a new complete issue of the journal is made available online. To register for TOC alerts go to www.ijccm.org/signup.asp.
- 2) RSS feeds

Really Simple Syndication (RSS) helps you to get alerts on new publication right on your desktop without going to the journal's website. You need a software (e.g. RSSReader, Feed Demon, FeedReader, My Yahoo!, NewsGator and NewzCrawler) to get advantage of this tool. RSS feeds can also be read through FireFox or Microsoft Outlook 2007. Once any of these small (and mostly free) software is installed, add www.ijccm.org/rssfeed.asp as one of the feeds.