

Evaluation of length of central venous catheter inserted via cubital route in Indian patients

Saurabh Joshi, Anita Kulkarni, A. K. Bhargava

Abstract Aim: Peripherally inserted central venous catheters (PICCs) are popular due to the ease of insertion, low cost and low risk of complications. Anteroposterior (AP) chest radiograph (CXR) is then obtained to assess the location of the catheter tip. But poor-quality X-rays remain a significant problem. We planned a study using radiopaque marker at sternal angle, as a radiological landmark, to relate height of the patient and optimal length of PICC fixation, at the antecubital fossa, and to know the incidence of malpositioning. Materials and Methods: A total of 200 patients aged above 20 years, scheduled for elective major cancer surgeries were studied. Vygoflex PUR, 16-G catheter, length 70 cm was used. The right or the left arm was chosen depending on the availability of veins. Catheter tip was observed in the post procedure CXR. Results: 200 patients [100 patients in group 1 (length of catheter fixation at antecubital fossa 45 cm) and 100 patients in group 2 (length of catheter fixation 50 cm)] were enrolled. The groups were further subdivided into 1a, 1b, 2a, 2b and results tabulated. Conclusions: Appropriate length of catheter fixation for group Ia was <45 cm, group Ib = 45 cm, group 2a = 50 cm, and for group 2b it was ≥50 cm. Gender and arm (right or left) did not have any bearing on the length of fixation. Incidence of malpositioning (15.5%) was more in right-sided catheters, more so, in short heighted people. PICC insertion via cubital route stands better compared with other routes, viz., Internal jugular vein IJV, subclavian and femoral.



Keywords: Carina, central venous catheter, optimal length, peripherally inserted central venous catheter, radiopaque

Introduction

Central venous catheter placement is often performed in clinical practice for the purpose of monitoring central venous pressure (CVP) to guide perioperative fluid replacement, administration of vasoactive drugs and rapid fluid administration. Peripherally inserted central venous catheters (PICCs) are especially useful for short-term use and in patients undergoing certain neurosurgical, otolaryngologic, oncosurgical and other

From:

Department of Anesthesiology, Rajiv Gandhi Cancer Institute and Research Centre, Rohini, New Delhi, India

Correspondence:

Dr. Saurabh Joshi, KD 75, Pitampura, Delhi - 88 Delhi, India E-mail: soshijo@gmail.com major surgical procedures involving massive fluid shifts, or when free access to neck and clavicle is either not possible^[1] or not desirable. PICC also avoids the physical discomfort and psychological distress associated with Trendelenburg position.^[1]

Recent studies have shown that the right tracheobronchial angle or carina is a reliable anatomical landmark for the correct placement of central venous catheters.^[2] A practical problem lies in identifying carina or right tracheobronchial angle in poor-quality chest radiographs. Malpositioning or suboptimal positioning can lead to complications like thrombosis, phlebitis, infections, accidental dislodgement, and catheter migration and catastrophic complications like cardiac tamponade.^[3-13]

Various methods such as anatomical landmarks,^[14,15] simple formulae,^[16] right atrial electrocardiography^[17-19] and echocardiography^[20] have been used to ensure correct placement of the CVC tip. We planned a study with 200 patients using radiopaque marker at sternal angle as a radiological landmark to confirm the tip location of PICC, to evaluate the relationship between height of the patient and length of fixation of PICC at the antecubital fossa, and to know the complication rates.

Materials and Methods

After getting approval from the institutional ethics committee, 200 patients aged above 20 years, scheduled for elective major cancer surgery, were studied. Vygoflex PUR, 16-G catheter, length 70 cm, was used for cannulation. The catheter was fixed at 45 cm for patients with a height between 141 and 160 cm (groups 1a and 1b) and at 50 cm for patients of height between 161 and 180 cm (groups 2a and 2b), viz., 1a = 141-150 cm, 1b = 151-160 cm (length of fixation at antecubital fossa is 45 cm); 2a = 161-170 cm, 2b = 171-180 cm (length of fixation at antecubital fossa is 50 cm).

The right or the left arm was chosen depending upon the availability of veins. All catheters were placed blindly. A check chest X-ray of the patient was done in the immediate postoperative period with the patient in supine position, radiopaque marker placed horizontally at sternal angle, and arms abducted and placed by the side of the patient.

The location of the tip was confirmed on chest X-ray. All the catheters were inserted ± 2 cm from the crease on the front of the elbow.

- *Optimal/acceptable* position was taken to be within 3 cm above and below the sternal angle/radiopaque marker [Figures 1 and 2].
- All the tip positions lying more than 3 cm above or below the sternal angle were taken as *suboptimal*.
- Coiled catheters or catheters with their tip reaching opposite sides were recorded as *malpositioned*.
- *Suboptimal* + *malpositioned* catheters taken *together* constitute *non-acceptable* catheter tips [Figure 3].

The outcome parameters, i.e., placement of catheter, location of the tip of PICC and malpositioning were statistically analyzed using chi-square test and binomial tests. Significance was taken at a *P* value of <0.05.

Results

1. The mean height in group 1 was 154.26 ± 4.86 cm and in group 2 was 171.87 ± 5.84 cm.

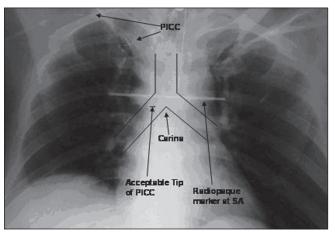

Figure 1: Acceptable (optimal) catheter tip

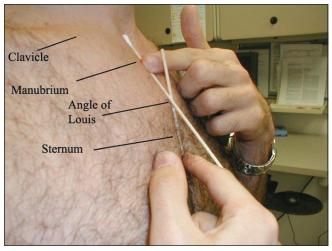

Figure 2: Site of placement of radiopaque marker (angle of Louis/sternal angle) marker not shown

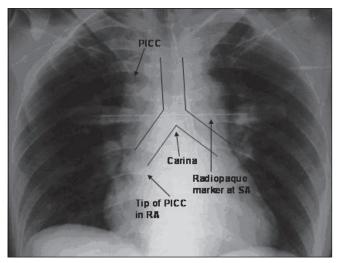

Figure 3: Non-acceptable (suboptimal) catheter tip

- 2. Most of the patients in group 1 were found to be females (89%) and in group 2 males (94%) dominated. 46% of the PICCs in group 1 and 65% in group 2 were acceptable.
- 3. The acceptability of tip of catheter fixed at 45 cm (group 1) increased with increase in height (24.2% in group 1a and 56.7% in group 1b) up to 160 cm and this increase in optimal positioning was significant statistically (P = 0.002) as derived from the chi-square test.
- 4. The acceptability of tip of catheter fixed at 50 cm (group 2) increased with increase in height (58.3% in group 2a and 71.2% in group 2b) but this increase in optimal positioning was not statistically significant (P = 0.179), showing the adequacy of this catheter length for both these subgroups.
- 5. For various heights, non-acceptable tip positions were further analyzed for suboptimal or malpositioned tips [Table 1 and 2].
- 6. The acceptability of catheter tip was not significantly different for various height groups, when compared from left and right sides (P > 0.05), showing no influence of side/arm chosen on tip positioning [Table 3].
- 7. Total number of catheters inserted from the right side was 148 (74%) and from the left side were 52 (26%). Thirty-one (21%) of the malpositioned catheters were right sided, whereas none of the catheters from the left side was malpositioned (P = 0.000).

Table I: Sumn	narized results fo	r catheter	fixation in various
groups			
Custom (hai-ha)	Ontinual astheter	Demonda fe	

Group (neight)	length (cm)	Remark for catheter tip
la (141–150 cm)	<45	Tip tends to lie below sternal angle
lb (151–160 cm)	45	Optimal tip position
2a (161–170 cm)	50	Optimal tip position
2b (171–180 cm)	≥50	Tip tends to lie above sternal angle

- 8. The incidence of malpositioning decreased from 30.3 to 1.9% with an increase in height from 141–150 to 171–180 cm, respectively. Ipsilateral IJV was the most common site for malpositioned PICCs (15 of 31), ipsilateral subclavian vein being the next common site (6 of 31). Some PICCs reached the contra lateral subclavian (3 of 31). Other sites were ipsilateral axillary vein (5 of 31) and contra lateral brachiocephalic vein (2 of 31).
- 9. Most of the malpositioning was in group 1 (22 of 31) and all the malpositioned catheters were right sided (31 of 31).

Discussion

Central venous catheters are used to provide secure access to the central circulation for CVP monitoring, administration of drugs, fluid resuscitation and total parenteral nutrition. PICCs offer the advantages of placement under local anesthesia, a low risk of major hemorrhage, no risk of pneumothorax and a lower cost. The position of these catheter tips is important because incorrect catheter tip placement may be associated with complications such as arrhythmias, thrombosis, phlebitis and cardiac perforation.

Various radiographic landmarks have been used to help identify and define the cephalad and caudal boundaries of the Superior vena cava (SVC).^[21] PICC tips within a distance of 30 mm above and 50 mm below the carina were considered to be in an acceptable central location. The rates of successful initial PICC tip placement quoted in literature vary from 44 to 99%.^[22-27] In our study, it was 55.5% which is in accordance with previous studies.

Ryu *et al.* concluded that CVC tip can be reliably placed near the carina level.^[15] Kim *et al.* concluded that using

Table 2: Height vs. tip positions for all subgroups						
Height	Acceptable tips	Non-acceptable (malpositioned) (%)	Non-acceptable (suboptimal)	Total (%)		
la (141–150 cm)	8	10 (30.3)	15	33 (100)		
lb (151–160 cm)	38	12 (17.9)	17	67 (100)		
2a (161–170 cm)	28	8 (16.7)	12	48 (100)		
2b (171–180 cm)	37	I (I.9)	14	52 (100)		

Left		Height in cm (group)	Right		P value of acceptability from
Acceptable (%)	Non-acceptable (%)		Acceptable (%)	Non-acceptable (%)	left and right sides
I (25.00)	3 (75.00)	141–150 (1a)	7 (24.10)	22 (75.90)	0.99
15 (60.00)	10 (40.00)	151–160 (2a)	23 (54.80)	19 (45.20)	0.67
10 (76.90)	3 (23.10)	161–170 (1b)	18 (51.40)	17 (48.60)	0.11
8 (80.00)	2 (20.00)	171–180 (2b)	29 (69.00)	13 (31.00)	0.7

the right third intercostal space as an anatomic landmark allows positioning of the catheter tip in the SVC near to but not in the RA in children ,^[28] Aslamy and colleagues suggested that the right tracheobronchial angle level constitutes the most reliable radiographic landmark. However, the right tracheobronchial angle and carina is difficult to identify, particularly on limited quality anterior-posterior chest radiographs.^[6]

Peres utilized patients' height to develop formulas to predict the optimum length of the catheter to be inserted for right internal or external jugular catheters, right infraclavicular subclavian catheters and left external jugular catheters.^[6]

An appropriate reference point for CVP measurement is the midpoint of the right atrium which anatomically lies, on average, a vertical distance of 5 cm under the sternal angle or angle of Louis, where the second rib meets the sternum and creates a bump on the sternum.^[29] Other evidences indicate that the trachea ends at its bifurcation at the level of the angle of Louis.^[30] It also marks approximately the beginning and end of the aortic arch, and the bifurcation of the trachea into the left and right main bronchi (carina) and the level of the intervertebral disc between T4 and T5.^[14,31-33]

In our study with sternal angle as the radiological landmark, height of the patient was found to correlate with length of catheter fixation. The puncture site was restricted to 2 cm above or below the cubital crease. Two predetermined lengths of catheter fixation were used, viz., 45 and 50 cm for heights greater than and lesser than 160 cm, respectively.

Venkatesan *et al.* found that though a central location was the most common tip position for right-sided PICCs, the brachiocephalic vein (ipsilateral) was the commonest location for left-sided ones.^[34] In contrast, our study showed that acceptable positioning of catheter tips was not statistically different for right- and left-sided catheters.

Venkatesan *et al.* reported 11% of PICC entering the IJV.^[34] An 18% incidence has been reported in two different studies by Ragasa and coworkers and Burgess and colleagues.^[22,35] The same incidence quoted in pediatric population ranges from 14 to 37%.^[36,37]

In the last group 2b, most of the catheters' tips lied in upper part of the optimal spectrum, i.e., within 3 cm above the sternal angle, and also, most of the suboptimal catheters were actually falling short of the desired upper limit of the optimal range. So, probably a further 20–25 mm increase in length of catheter fixation would further increase the number of acceptable observations. This needs to be studied.

In our study, all the catheters were inserted while monitoring ECG. As soon as the ventricular ectopics were noted, the catheters were withdrawn by about 2 cm (and the cases were excluded from study). There were five such cases. This resulted in return of normal sinus rhythm and no medications were required for the control of the arrhythmias. All the patients were monitored perioperatively for arrhythmias and no significant observations could be made.

Our study shows that sternal angle is a reliable anatomic landmark, easily identifiable (with the help of radiopaque marker placed on it), on a poor-quality chest radiograph (where carina is not visible clearly), and can be used for optimal positioning of PICC tip. The length of fixation of PICC correlates well with the height of the Indian patient.

Conclusions

This study shows that length of catheter fixation correlates well with height of the patient as follows.

- 1. 141–150 cm (group 1a): catheter length should be less than 45 cm.
- 2. 151–160 cm (group 1b): catheter length should be 45 cm.
- 3. 161–170 cm (group 2a): catheter length should be 50 cm.
- 4. 171–180 cm (group 2b): catheter length should be ≥50 cm.
- 5. The arm chosen does influence the optimal positioning of PICC tip but not in a manner which is statistically significant ($P \neq 0.05$).
- 6. 55.5% of the catheter tip placements were acceptable.
- 7. The incidence of malpositioning of catheter tips is 15.5%.
- 8. Right-sided PICCs are more prone to malpositioning, predominantly in short heighted people, the most common site of malpositioning being ipsilateral IJV.

References

- 1. Gupta B, Custer RM, Halim MY. An improved technique for antecubital central line placement. Anesth Analg 1994; 78:604.
- Schuster M, Nave H, Piepenbroek S, Pabst R, Panning B. The carina as a landmark in central venous catheter placement. Br J Anaesth 2000; 85:192-4.
- Holt MH. Central venous pressure via peripheral veins. Anesthesiology 1967; 28:1093-5. Available from: http://journals.lww.com/ anesthesiology/citation/1967/11000/central_venous_pressures_via_ peripheral_veins.27.aspx [last accessed on 2010 Aug 28].

- Tocino IM, Watanabe A. Impending catheter perforation of superior vena cava: Radiographic recognition. AJR Am J Roentgenol 1986;146:487-90.
- Duntley P, Siever J, Korwes ML, Harpel K, Heffner JE. Vascular erosions by central venous catheters: Clinical features and outcome. Chest 1992;101:1633-8.
- Peres PW. Positioning central venous catheters: a prospective study. Anaesth Intensive Care 1990;18:536-9.
- Aldridge HE, Jay AW. Central venous catheters and heart perforation. CMAJ 1986;135:1082-6.
- Mukau L, Talamini MA, Sitzmann JV. Risk factors for central venous catheter related vascular erosions. JPEN J Parenter Enteral Nutr 1991;15:513-6. Available from: http://www.ncbi.nlm.nih.gov/ pubmed/1942462 [last accessed on 2010 Aug 28].
- Kalen V, Medige TA, Rinsky LA. Pericardial tamponade secondary to perforation by central venous catheters in orthopaedic patients. J Bone Joint Surg Am 1991;73:1503-6.
- McGee DC, Gould MK. Preventing Complications of Central Venous catheterization. N Engl J Med 2003;348:1123-33.
- 11. Fletcher SJ, Bodenham AR. Safe placement of central venous catheters: Where should the tip of the catheter lie. Br J Anaesth 2000;85:188-91.
- Orme RM, McSwiney MM, Chamberlain-Webber RF. Fatal cardiac tamponade as a result of a peripherally inserted central venous catheter: A case report and review of the literature. Br J Anaesth 2007;99:384-8.
- Caruso LJ, Gravenstein N, Layon AJ, Peters K, Gabrielli A. A better landmark for positioning a central venous catheter. J Clin Monit Comput 2002;17:331-4.
- Ezri T, Weisenberg M, Sessler DI, Berkenstadt H, Elias S, Szmuk P, et al. Correct depth of insertion of right internal jugular central venous catheters based on external landmarks: Avoiding the right atrium. J Cardiothorae Vase Anesth 2007;21:497-501.
- Ryu HG, Bahk JH, Kim JT, Lee JH. Bedside prediction of the central venous catheter insertion depth. Br J Anaesth 2007;98:225-7.
- Czepizak CA, O'Callaghan JM, Venus B. Evaluation of formulas for optimal positioning of central venous catheters. Chest 1995;107:1662-4.
- Joshi AM, Bhosale GP, Parikh GP, Shah VR. Optimal positioning of right-sided internal jugular venous catheters: Comparison of intraatrial electrocardiography versus Peres' formula. Indian J Crit Care Med 2008;12:10-4.
- Gebhard RE, Szmuk P, Pivalizza EG, Melnikov V, Vogt C, Warters RD. The accuracy of electrocardiogram controlled central line placement. Anesth Analg 2007;104:65-70.
- Watters VA, Grant JP. Use of electrocardiogram to position right atrial catheters during surgery. Ann Surg 1997;225:165-71.
- Jeon Y, Ryu HG, Yoon SZ, Kim JH, Bahk JH. Transesophageal echocardiographic evaluation of ECG-guided central venous catheter placement. Can J Anaesth 2006;53:978-83.
- 21. Vesely TM. Central venous catheter tip position: A continuing

controversy. J Vasc Interv Radiol 2003;14:527-34.

- Ragasa J, Shah N, Watson RC. Where antecubital catheters go: A study under fluoroscopic control. Anesthesiology 1989; 71:378-80.
- James L, Bledsoe L, Hadaway LC. A retrospective look at tip location and complications of peripherally inserted central lines. J Intraven Nurs 1993;16:104-9.
- Neuman ML, Murphy BD, Rosen MP. Bedside placement of peripherally inserted central catheters: a cost-effectiveness analysis. Radiology 1998;206:423-8.
- Deitel M, McIntyre JA. Radiographic confirmation of site of central venous pressure catheters. Can J Surg 1971;14:42-52.
- Johnston AO, Clark RG. Malpositioning of central venous catheters. Lancet 1972;2:1395-7.
- Bridges BB, Carden E, Takacs FA. Introduction of central venous pressure catheters through arm veins with a high success rate. Can Anaesth Soc J 1979;26:128-31.
- Kim KO, Jo JO, Kim HS, Kim CS. Positioning internal jugular venous catheters using the right third intercostal space in children. Acta Anaesthesiol Scand 2003;47:1284-6.
- Magder S. Invasive intravascular hemodynamic monitoring: Technical issues. Crit Care Clin 2007;23:401-14.
- Sayeed RA, Darling GE. Surface anatomy and surface landmarks for thoracic surgery. Thorac Surg Clin 2007;17:449-61.
- Evron S, Weisenberg M, Harow E, Khazin V, Szmuk P, Gavish D, et al. Proper insertion depth of endotracheal tubes in adults by topographic landmarks measurements. J Clin Anesth 2007;19:15-9.
- Dudek RW. High-yield lung. Philadelphia: Lippincott Williams and Wilkins; 2005. p. 15.
- Ellis H, Feldman S, Harrop-griffiths W. Anatomy for anesthetists. 8th ed. NY: Blackwell; 2004. p. 49.
- Venkatesan T, Sen N, Korula PJ, Surendrababu NR, Raj JP, John P, et al. Blind placements of peripherally inserted antecubital central catheters: Initial catheter tip position in relation to carina. Br J Anaesth 2007;98:83-8.
- Burgess GE 3rd, Marino RJ, Peuler MJ. Effect of head position on the location of venous catheters inserted via basilica veins. Anesthesiology 1977;46:212-3.
- Fricke BL, Racadio JM, Duckworth T, Donnelly LF, Tamer RM, Johnson ND. Placement of peripherally inserted central catheters without fluoroscopy in children: Initial catheter tip position. Radiology 2005;234:887-92.
- Chaturvedi A, Bithal PK, Dash H, Chauhan RS, Mohanty B. Catheter malplacement during central venous cannulation through arm veins in pediatric patients. J Neurosurg Anesthesiol 2003;15:170-5.

Source of Support: Nil, Conflict of Interest: None declared.

Dispatch and return notification by E-mail

The journal now sends email notification to its members on dispatch of a print issue. The notification is sent to those members who have provided their email address to the association/journal office. The email alerts you about an outdated address and return of issue due to incomplete/incorrect address.

If you wish to receive such email notification, please send your email along with the membership number and full mailing address to the editorial office by email.